



Memory. What does our brain do with all those information?



Often information comes in random lists
and they are about as manageable as a
whole bunch of leaves on the ground



We might be able to sort them by subjects,
but they are still really hard to access



But what if the leaves are on the tree. Then you can follow different branches to a specific leaf. Even if you can't get to the one leaf right away, maybe you can get close enough so you can look around in the right place.



We may need to take interesting turns to get to the information, but we can get there.



I know it would be wonderful if we can go straight to the leaf we want each time. But can you imagine building a different ladder for each leaf we need to get to?



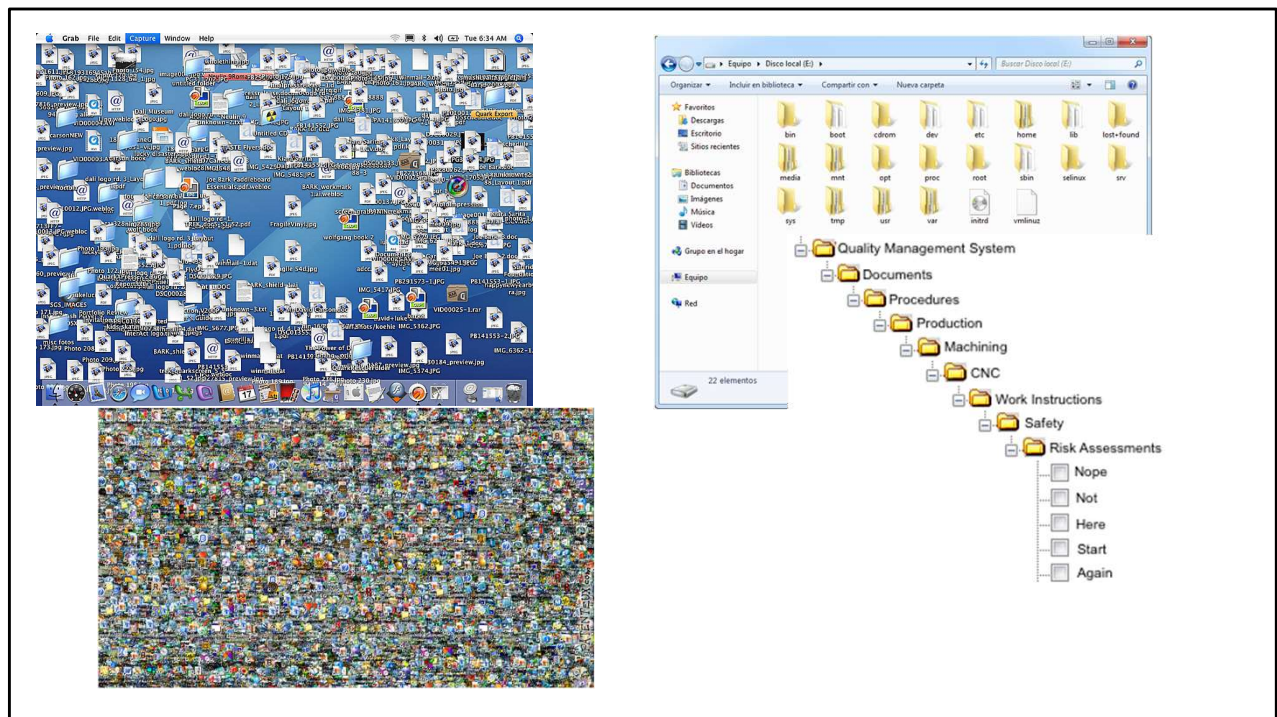

I hope your computer desktop does not look like this. Or even worse, this. But this is how most of us learn new materials. Is there any wonder that we lose the information quickly?

But what if your information was sorted. Then it's much easier to find.

Bones: Head (15) Frontal, Parietal, Occipital, Temporal, Sphenoid, Zygomatic, Maxilla, Mandible, Nasal, Ethmoid, Vomer, Inferior Nasal Concha, Lacrimal, Palatine, Hyoid Bones: Body (9) Vertebrae, Cervical Vertebrae, Atlas, Axis, Thoracic Vertebrae, Lumbar Vertebrae, ribs (7 true, 3 false, 2 floating), Sternum, Scapula, Clavicle Bones: Upper Extremities (14) Humerus, Radius, Carpal, Ulna, Meta Carpal, Phalanges, trapezium, Trapezoid, Capitate, Hamate, Scaphoid, Lunate, Triquetrum, Pisiform Bones: Lower Extremities (18) Pelvis, Ilium, Ischium, Pubis, Femur, Patella, Tibia, Fibula, Tarsal, Meta Tarsal, Phalanges, Talus, Navicular, Cuneiform (medial, intermediate, lateral), Cuboid, Calcaneus Brain (16) Third Ventricle, Thalamus, Hypothalamus, Optic Chiasma, Pituitary Gland, Pons, Midbrain, Fourth Ventricle, Medulla Oblongata, Brain Stem, Cerebellum, Fornix, Mammillary Body, Septum Pellucidum, Corpus Callosum, Cerebral Hemisphere Cranial Nerves (12) I. Olfactory II. Optic III. Oculomotor IV. Trochlear V. Trigeminal VI. Abducens VII. Facial VIII. Vestibulocochlear IX. Glossopharyngeal X. Vagus XI. Accessory XII. Hypoglossal Digestive System (19) Stomach, Duodenum, Esophagus, Pancreas, Common Bile Duct, Gall Bladder, Liver, small intestine, Jujunum, Ileum, Large intestine, Cecum, Appendix, Ascending Colon, Transverse Colon, Descending Colon, Sigmoid Colon, Rectum, Anus Regions (6) Hypochondriac (L/R), Epigastric, Lumbar (L/R), Umbilical, Iliac (L/R), Hypogastric	Ear (16) Cochlea, Cilia, Semicircular Canals, Stirrup, Stapes, Anvil, Incus, Hammer, Malleus, Ear Drum, Tympanic Membrane, Outer Ear (external auditory) Canal, Pinna, Auricle, Eustachian Tube, Cochlea Nerve (Vestibular nerve? Off the back of the ears) Heart (13) Superior Vena Cava, Inferior Vena Cava, Right Atrium, Tricuspid Valve, Right Ventricle, Pulmonary Valve, Pulmonary Artery, Pulmonary Vein, Left Atrium, Mitral Valve, Left Ventricle, Aortic Valve, Aorta Urinary System (12) Suprarenal Gland, Adrenal Gland, Cortex, Medulla, Pyramid, Papilla, Calyx, Pelvis, Renal Column, Renal Column, Ureter, Urinary Bladder, Urethra Integumentary System (18) Subcutaneous layer, Adipose Tissue, Dermis, Epidermis, Eccrine Gland, Pores, Hair Follicle, Sebaceous Gland, Arrector Pili Muscle, Thermoreceptor, Nociceptor, Pacinian Corpucle, Meissner's Corpuscle, Corenum, Lucidium, Granulosum, Spinosum, Basale Cardiac Wall (6) Fibrous Pericardium, Parietal Pericardium, Pericardial cavity, Visceral Pericardium, Endocardium, Myocardium Planes and Directions (20) Sagittal Plane, Coronal Plane, Transverse Plane, Anterior/ventral, Posterior/Dorsal, Superior/Cranial/Cephalic, Inferior/Caudal, Proximal, Distal, Medial, Ipsilateral, Deep, Superficial, Intermediate, Intermediate Long Bone (8) Hyaline cartilage, Epiphysis, Cancellous Bone, Epiphyseal Plate, Diaphysis, Compact Bone, Periosteum, Medullary/marrow cavity Eye (15) Conjunctiva, cornea, pupil, anterior chamber, aqueous humor, iris, Ciliary Muscle, lens, Choroid, Vitreous chamber, Sclera, Retina, Macula, Fovea, Rectus Muscle, Optic nerve Nerve cell ()	Organization (8) Atom, Molecule, Organelle, Cell, Tissue, Organ, System, Organism Respiratory System () Cell () Cell membrane, centrosome, cytoplasm, golgi apparatus, lysosome, mitochondrion, nuclear membrane, nucleolus, nucleus, ribosome, rough endoplasmic reticulum, smooth endoplasmic reticulum, vacuole Mitosis (6) Interphase, Prophase, Pro-Metaphase, Metaphase, Anaphase, Telophase Arm (6) Triceps Brachii, Extensor Carpi Radialis Longus, Extensor Carpi Ulnaris, Flexor Carpi Ulnaris, Extensor Digitorum, Biceps Brachii, Brachialis, Brachioradialis, Flexor Carpi Radialis, Flexor Carpi Ulnaris, Plamaris Longus, Pronator Teres Back (10) Trapezius, Deltoid, Latissimus Dorsi, Phomideus Major, Levator Scapulae, Suprspinatus, Infraspinatus Teres Minor, Teres Major, Serratus Anterior Head (10) Epicranius Occipitalis, Epicranius Frantalis, Temporalis, Orbicularis Oculi, Orbicularis Oris, Buccinator, Masseter, Platysma, Sternocleidomastoid, Zygomaticus Legs Back (8) Gluteus Maximus, Gluteus Medius, Gracilis, Biceps Femoris, Semimembranosus, Semitendinosus, Gastrocnemius, Soleus Leg Front (6) Gracilis, Rectus Femoris, Sartorius, Tensor Faciae latae, Vastus Lateralis, Vastus Medialis Thoracic (6) Deltoid, External Oblique, Pectoralis Major, Pectoralis Minor, Rectus Abdominus, Serratus Anterior Cardiac Wall () Long Bone () Endocrine System ()
---	--	---